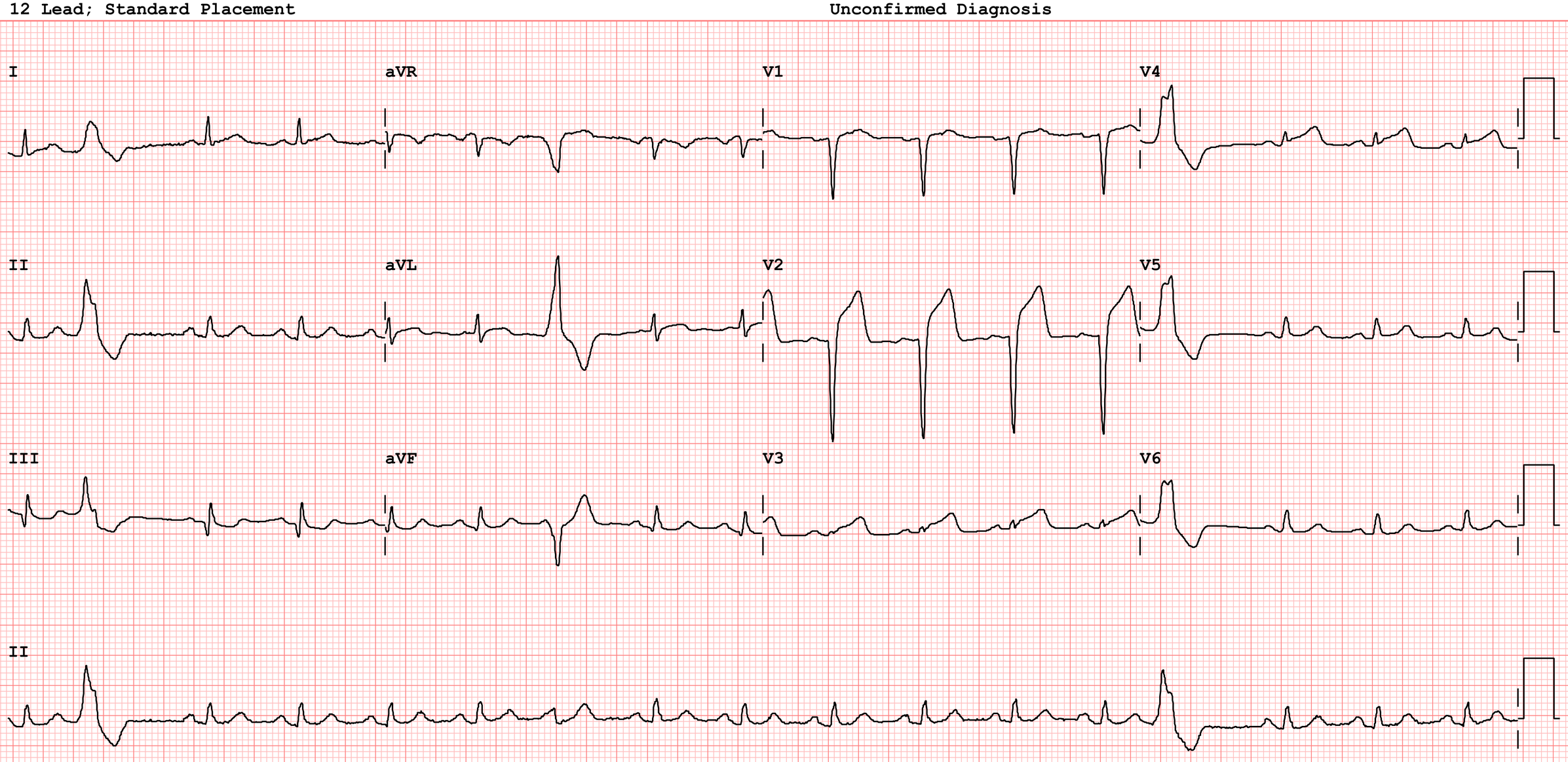
DOMMATI VENKATASWAMY 28/07/2022 20:06:44

59 Years Male SRINIVASA HEART CENTRE,HNK,WGL.

Rate	101	. SINUS TACHYCARDIA.....rate> 99
RR	594	. MULTIFORM VENTRICULAR PREMATURE COMPLEXES.....short R-R, variable morphology
PR	135	. PROBABLE ANTEROSEPTAL INFARCT, RECENT.....Q, ST>0.15mV, T neg, V1-V2
QRSD	91	. LATERAL LEADS ARE ALSO INVOLVED.....lat Q or ST-T abnormalities
QT	307	
QTcB	398	
QTcF	365	
--AXIS--		
P	60	
QRS	40	
T	29	

- ABNORMAL ECG -

12 Lead; Standard Placement Unconfirmed Diagnosis



Device: Speed: 25 mm/sec Limb: 10 mm/mV Chest: 10.0 mm/mV F 60~ 0.15-150 Hz 100B CL P?